RESEARCH

Open Access



Role of ultrasound and colored Doppler examination in the diagnosis and the classification of the superficial soft tissue vascular anomalies

Asmaa Hussein Ibrahim Habib^{1*}, Khalid Helmy El-Kaffas², Ahmed Sayed Mustafa³ and Shady Nabil Mashour¹

Abstract

Background: Vascular anomalies are congenital lesions of abnormal vascular development, and a primary distinction have to be made between a vascular tumor and a vascular malformation, hemangiomas are considered the commonest vascular tumor, correct diagnosis is imperative for appropriate treatment. In this report, we tried to verify the role of ultrasonography and Doppler examination in the initial diagnosis, the classification of vascular anomalies and in the post-treatment follow-up.

Results (main findings): This report included cases of vascular anomalies who attended the interventional radiology department as well as the vascular anomaly clinic in Abo El-Rish hospitals during the period 2019 through 2021. Data of all patients attending the clinic were prospectively examined. Files of 60 cases with vascular anomalies were available for review. The diagnosis of vascular anomalies was done according to their history and characteristic findings at clinical examination as well as U/S and color Doppler examinations, MRI and angiographic studies were done as needed. A significant female predominance was noticed. A significant predominance in the head and neck region was noticed (60%). Treatment was individualized according to each case; propranolol was chosen as the first line of treatment in IH. Intra-lesional steroids injections were done in hemangiomas, and intra-lesional bleomycin was done in venous and lymphatic malformations, endovascular embolization was done in high flow vascular malformations.

Conclusion: Ultrasound and color Doppler examination were effective and accurate methods in the diagnosis, the classification of superficial soft tissue vascular anomalies, the detection of early complications and in the follow-up after different treatment methods applied, it was also beneficial in the exclusion of non-vascular lesions.

Keywords: Vascular anomalies, Ultrasound, Doppler, Infantile hemangiomas, Venous, Lymphatic, Arterial malformations

*Correspondence: semsem145@hotmail.com

¹ Department of Diagnostic and Interventional Radiology, Faculty of Medicine, Cairo University, 1 Kasr El-ainy Street From El-kalig, Cairo, Egypt

Full list of author information is available at the end of the article



Background section

Vascular anomalies most commonly present in childhood by one of three manifestations: a cutaneous lesion with or without a characteristic appearance, a deeper palpable soft-tissue mass without diagnostic cutaneous features or a secondary clinical expression due to a recognized malformative syndrome [1].

Imaging may be employed if the deep extent of the lesion is unclear (such as a peri-orbital cutaneous

© The Author(s) 2022. **Open Access** This article is licensed under a Creative Commons Attribution 4.0 International License, which permits use, sharing, adaptation, distribution and reproduction in any medium or format, as long as you give appropriate credit to the original author(s) and the source, provide a link to the Creative Commons licence, and indicate if changes were made. The images or other third party material in this article are included in the article's Creative Commons licence, unless indicated otherwise in a credit line to the material. If material is not included in the article's Creative Commons licence and your intended use is not permitted by statutory regulation or exceeds the permitted use, you will need to obtain permission directly from the copyright holder. To view a copy of this licence, visit http://creativecommons.org/licenses/by/4.0/.

abnormality that suggests the presence of an intra-orbital component that could ultimately impair vision) or its distribution implies a significant associated anomaly (such as a lesion overlying the lumbar spine that suggests an underlying tethering of the spinal cord) [2].

Ultrasonography (US) serves a great purpose due to its superficial spatial resolution, ability to allow assessment of fluid and vascularity, lack of ionizing radiation or need for sedation and dynamic capabilities, it is also readily available and relatively of a low cost [3] (Figs. 1, 2).

In this report, we present our experience over the last 2 years in the diagnosis and management of different cases of vascular anomalies.

Methods

This report included cases of vascular anomalies who were attending the interventional radiology department as well as the vascular anomaly clinic in Abo El-Rish hospitals during the period 2019 through 2021. This study was approved through expedited review by the scientific/ ethical committee of the Diagnostic and Interventional Radiology department as well as the ethical committee at the faculty of medicine, Cairo University under the code (D-26-2019).

Page 2 of 12

This study included 60 patients (42 females and 18 male), Ultrasonography and Doppler examination of different vascular anomalies were done as well as interventional or pharmacological treatment. They included females and males. Their ages ranged between 7 days and 50 years.

Our study was an observational prospective study with that a convenient sample of population was taken.

Inclusion criteria were any patient having vascular anomaly and *exclusion criteria* included lesions who were previously treated or operated upon.

Radiological findings: ultrasonographic and Doppler examination

All patients had standardized ultrasonography of the vascular soft tissue swelling with that excess gel was used. Linear high frequency probes were used to perform ultrasound examinations, then color Doppler examinations were performed, examination of the lesions were done with special techniques as Valsalva maneuver, compression of the lesion and limb dependency as needed.

Ultrasound examinations were performed using GE Logic pro 6 and Canon Avio 500 ultrasonographic devices (7–14 MHz) transducers, if treatment was applied, examinations before and after therapy were

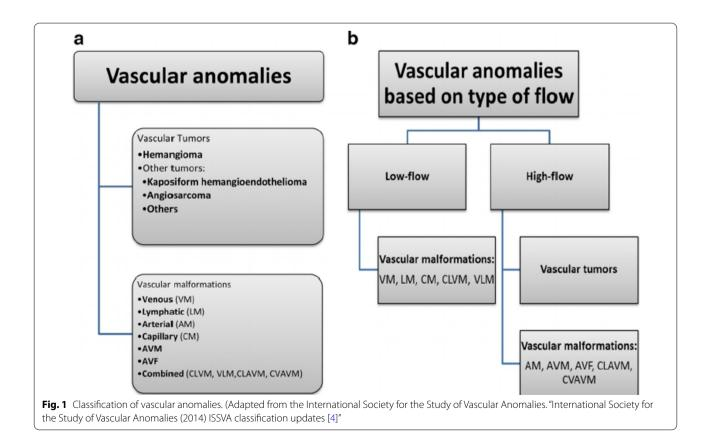

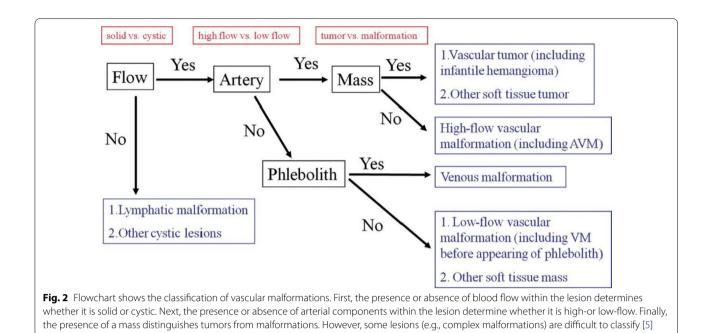

done, and comparison was performed to delineate the effect of it (measurements of size of the lesion, number of vessels per diameter area, types of flow; low, high or mixed flow, peak systolic velocities, resistivity indices... etc.). The average duration time of the examination ranged between 15 and 20 min, the average follow-up time was 1 month.

In ultrasound imaging of vascular anomalies, B mode imaging is used to define the lesion profile; e.g.,: lesions with a solid appearance in ultrasound imaging are usually vascular tumors, whereas malformations consist of elements with a sponge-like appearance. Color and power Doppler as well as pulsed wave imaging must be used. Color Doppler imaging provides information on the presence of blood flow. Pulsed Doppler imaging reveals information on the hemodynamic characteristics of the vessels of the anomaly [6].

Differentiating venous and lymphatic malformations could be done by clinical background, MR imaging (illustrated in Table 1) and most importantly U/S and Doppler imaging (detailed in the next paragraphs), an overlap between both malformations may be seen in clinical practice with some cases show combined veo-lymphatic malformation, this will not usually affect the treatment plan as both are treated by injection sclerotherapy.

Sonographically, venous malformations appeared as well-margined masses with a heterogeneous echo-structure, the mass is always well compressible. Sometimes, it is possible to identify anechoic tubular structures that are recognized as vascular channels with the presence of a phlebolith (i.e., an intra-lesional calcification) [8]. In the color Doppler examination, venous malformations are slow flow lesions. Vascular density is very low, a light compression on the lesion may be useful to reduce the caliber of the vessels and try to increase the velocity of the intravascular flow [9].

With US the most frequent macrocystic lymphatic malformations appear as lesions containing numerous cystic formations of variable dimensions with liquid content separated by thin hyperechogenic septa, the lesion is deformable, and compression with the probe alters the shape of the cysts [10].

We had not encounter microcystic type of lymphatic malformation in our study.

High flow arterial malformations present at pulsed wave with spectra of high peak velocities and rather high diastolic flow velocities resulting in a low (< 0.5) resistance index (RI) [11].

No definite cut-off values were determined in the literature for RI and PSV differentiating low and high flow malformations.

Other imaging modalities were done as needed, results of U/S and colored Doppler examination were compared to MR imaging in cases of venous and lymphatic malformations, it was compared to angiography either CT or conventional in case of high flow malformations and compared to the clinical data in cases of infantile hemangiomata.

While comparing the categorical data, Chi square test or Fisher's exact test were performed as appropriate, the diagnostic accuracy (sensitivity and specificity) of U/S and other modalities were calculated as well as positive and

Vascular anomalies	Clinical features	MR imaging features*	Treatment
Vascular tumors			
Infantile hemangioma	Proliferating phase: occurs in 1st few weeks of life; rapidly growing lesion; strawberry-like, pulsatile, warm mass	Proliferating phase: well-defined lobulated mass, low SI on T1WI, high SI on T2WI, flow voids on SE images, no perilesion edema, early homogeneous enhancement	None (propranolol)
	Involuting phase: grayish dark red mass; complete regression at age 7–10 y	Involuting phase: fat replacement (high SI on T1WI), decreased enhancement	
Low-flow vascular malformations	mations		
Venous	Occurs in childhood or early adulthood; blue, soft, compressible, non- pulsatile mass; grows proportionally with the child without regression	Septated lobulated mass without mass effect, phleboliths (low SI), fluid-fluid levels, low SI on T1 WI, high SI on T2WI, no flow voids on SE images, infiltrates tissue planes, surrounding edema possible, no arte- rial or early venous enhancement, slow gradual enhancement, diffuse enhancement on delayed images	Percutaneous sclerotherapy
Lymphatic	Occurs in childhood; smooth, noncompressible, rubbery mass; grows proportionally with the child without regression	Septated lobulated mass, fluid-fluid levels, low SI on T1WI, high SI on T2WI, no flow voids on SE images, infiltrates tissue planes; if macro-cystic, has rim and septal enhancement; if microcystic, no significant or slight diffuse enhancement	Percutaneous sclerotherapy
Capillary	Occurs at birth; cutaneous red discoloration; grows proportionally with Skin-thickness lesion the child without regression	Skin-thickness lesion	None
High-flow vascular malformations	mations		
AVM	Occurs in childhood or early adulthood; red, pulsatile, warm mass with a thrill; grows proportionally with the child without regression	No well-defined mass; enlarged feeding arteries and draining veins; flow voids on SE images; infiltrates tissue planes; early enhancement of enlarged feeding arteries and nidus with shunting to draining veins	Transarterial embolization
*the guide reference in our	*the guide reference in our study in the classification of venous and lymphatic malformations compared toultrasound and Doppler examination	trasound and Doppler examination	

Table 1 Clinical and MR imaging features of different vascular anomalies $\left[7 \right]$

negative predictive values, *p* values less than 0.05 were considered statistically significant.

Treatment options

Oral propranolol was given (Indral) at 2–3 mg/kg/day divided into three doses per day, good history taking, electrocardiography (ECG) and echocardiographic examinations were done prior to its administration to excluded cardiac abnormalities, a mean period of 6 months was applied for effective outcomes.

Intra-lesional injection of Betamethasone sodium phosphate 4 mg/Dipropionate 10 mg (Betafos 2 ml ampoule, Egypt) was done in some cases of infantile hemangiomas, total dose varied from 0.1 to 1 cc according to the lesion size, sessions were repeated every other week for average 2–3 times to reach effective results, U/S guidance was performed.

Intra-lesional injection of Bleomycin (Bleocin 15 mg vial)/Albumin (Buminate 20%) mixture in cases of lymphatic and venous malformations was done, the dose was calculated as 0.5 mg/kg body weight not exceeding 10 units at a time, U/S as well as fluoroscopic guidance were done, injection of contrast material iohexol (Omnipaque 300 mg) was done prior to the sclerosing material injection to differentiate the types of venous and lymphatic malformations.

Endovascular embolization using glue (Histoacryl) through micro-catheters was done in cases of high flow vascular malformations, we didn't need to do venous side compression in our cases.

Interval follow-up

In our study, follow-up of our patients were done by U/S every 1 month after receiving medications and 1 month after intra-lesional injections, unless post-injection complaints were reported.

Results

This study included 60 patients. They included 42 females and 18 males with their ages ranged between 7 days and 50 years, all of them had soft tissue swellings, suspected to be vascular (Table 2).

The frequency and percentage according to sex in the study population are tabulated by a chart, male patients represented 30% while female population represented 70% (Figs. 3, 4; Table 3).

 $\label{eq:constraint} \textbf{Table 2} \ \ \ the \ \ maximum, \ minimum, \ median, \ mean \ \ \& \ \ standard \ deviation (SD) \ of \ the \ age$

	Minimum	Maximum	$Mean\pmSD$
Age (in years)	0.02	50	12.2±9.4888

Venous malformations

53 patients did MR and US examinations, ultrasound detected venous malformations in 26 patients with vascular swellings same as MRI imaging with the U/S had superiority in determining the type of flow in venous malformations (while MR could not differentiate), it also helped in the detection of cystic spaces, their compressibility, MR imaging had advantage in the detection of larger and deeper lesions extent (Table 4; Fig. 5).

Sensitivity = 100%, Specificity = 100%, Positive predictive value = 100%, Negative predictive value = 100%, Accuracy = 100%

Lymphatic malformations

Ultrasound detected lymphatic malformations in 9 patients with vascular swellings same as MRI imaging, U/S failed to detect the exact extensions of two patient's

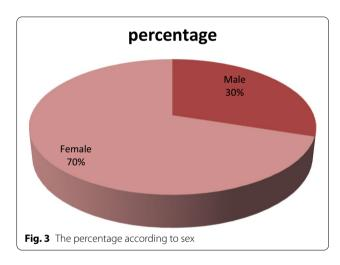

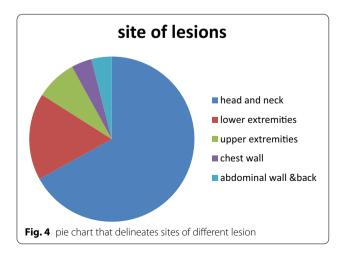

Table 3 The distribution of 11 pathological entities, which were diagnosed by all utilized imaging modalities in 60 soft tissue vascular and non-vascular lesions

Pathological entities	Frequency	Percentage (%)		
Venous malformations	27	45		
Lymphatic malformations	9	15		
Infantile hemangioma	8	13.3		
Congenital hemangioma	2	3.2		
High flow arterial malformation	6	10		
Sturge weber	1	1.7		
Klippel trenaunay weber syndrome	1	1.7		
Skin nevus	3	5		
Congenital varicose veins	1	1.7		
Angiolipoma	1	1.7		
Neurofibroma	1	1.7		
Total	60	100		

Table 4 Comparison between US & MRI in the detection of site and exact lesion extensions and characterization of the venous malformations

	Positive cases		Negative cases	
	True	False	True	False
Venous malformations				
U/S	27	0	26	0
MRI	27	0	26	0
Percentage of detection of venous malformation in U/S and MRI	51%	0%	49%	0%

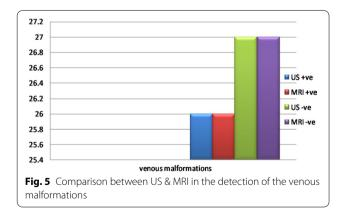

that having veno-lymphatic malformations of the orbit; especially in the retro-orbital regions (Table 5).

Table 5 Comparison between US & MRI in the detection and characterization of the lymphatic malformations (dilated cystic spaces)

	Positive cases		Negative cases	
	True	False	True	False
Lymphatic malformations				
U/S	7	0	44	2
MRI	9	0	46	0
Percentage of U/S detection of lymphatic malfomation	13.2%	0%	87%	3.77%

Table 6 Comparison between US & angiography (eitherendovascular or CT angiography) in the detection andcharacterization of the high flow malformations

	Positive cases		Negative cases	
	True	False	True	False
Arterial malformations				
U/S	7	0	1	0
Conventional angiography	7	0	1	0
Percentage of detection of arterial malformations in U/S and conventional angiography	87.5%	0%	12.5%	0%

Statistical analysis of these results showed significant agreement (p value < 0.002) and no significant statistical difference between the two modalities in the detection of lymphatic malformations, U/S have superiority detection of cystic spaces, compressibility, dynamic examination and in the classification of lymphatic malformations, MR imaging had advantage in the detection of deeper and retro-orbital lesions. Sensitivity = 77.8%, specificity = 100%, positive predictive value = 77.8%, negative predictive value = 100%, accuracy = 96.2%

Arterial malformations

Ultrasound and color Doppler examination detected high flow malformations in 8 patients same as in different angiographic examinations (Table 6).

One negative patient was diagnosed as congenital varicose vein and had no arterial flow in Doppler examination nor feeding vessel in conventional angiographic examination, statistical analysis of these results showed significant agreement (p value < 0.001).

Follow-up by U/S and color Doppler

Follow-up of 43 patients was done after treatment; 34 received bleomycin by intra-lesional subcutaneous injection (U/S guided), and 2 received endovascular sclerosing agent (Glue) (angiographic guided), 5 received propranolol, and 2 received subcutaneous corticosteroids injections (Fig. 6).

Discussion

Vascular anomalies are classified into vascular tumors and vascular malformations. Vascular tumors demonstrate endothelial cell hyperplasia (commonest is infantile hemangioma) and tend to involute. In contrast, malformations have flattened endothelial cells and do not involutes spontaneously [12].

The ultrasound examination, however, has intrinsic limits. It cannot clearly define the limits in the case of very extensive and deep lesions, and it presents difficulties in exploring some areas such as those near bony and air-filled structures [13].

Cerbu et al. [14] concluded that most used imaging technique for diagnosing vascular anomalies in children is the U/S.

In our study; we aimed to determine the effectiveness and accuracy of U/S and color Doppler examination in evaluation of vascular anomalies, we enrolled 60 patient who met the inclusion criteria, there mean age was 12.2 ± 9.5 years.

Gender prevalence

Our study included 42 female and 18 male with the ratio 3:1, this agreed with the revised ISSVA 2014 classifications of vascular anomalies which showed same ratio of vascular anomalies seen in male and female patients (mainly in infantile hemangiomata).

Pathological entities

Our study was comprehensive and enrolled most of common vascular anomalies, in contrast to other studies as

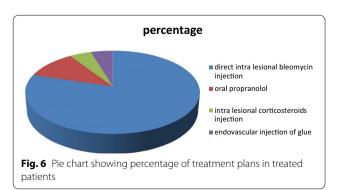

in Flors et al. [7], who were more concerned by venous malformations and Ballah et al. [15] who did their study about lymphatic malformations.

Lesion location

In our study, we found that 67% of the lesions were in the head and neck, 25% of the lesions were in extremities, and 8% were in the trunk.

Flors et al. [7] illustrated that venous malformations occur in the head and neck with 40% percentage, the trunk (20%), extremities encompass approximately 40%.

Lesions detection and classifications I-Venous malformations

In our study, we compared the definition of venous malformations between two modalities U/S, color Doppler and MR examinations, we found that U/S can define 100% of lesions dimensions as well as lesions characterization, U/S had the superiority in determining the type of flow either low or high, it had superiority in the detection of cystic spaces and assessing the compressibility of lesions, MR imaging had advantage in the detection of larger and deeper lesions extent, Samadi and Salazar [1]; stated that US evaluation was the first modality for diagnosis of VM, MRI can provide significant information for treatment planning and improvement of symptoms (Figs. 7, 8).

II-Lymphatic malformations

In our study, we compared the extent and characterization of lymphatic malformations between U/S and MR examination, we found that U/S have superiority detection of cystic spaces and compressibility of the lesions, it was superior in the classification of lymphatic malformations, MR imaging had advantage in detection of deeper lesions and retro-orbital lesions.

Lymphatic malformations were represented in our study and were efficiently seen and diagnosed by U/S imaging (Figs. 9, 10).

III. High flow arterial malformations

In high flow arterial malformations, U/S and color Doppler were compared to angiography either CT or conventional, and they agreed in diagnosis of high flow malformations and showing their extensions; yet, angiography showed detailed assessment of the supplying arteries, and interventional angiography was used in therapy, No significant statistical difference between the two modalities in the detection of high flow malformations.

In this study, high flow arterial malformation showed by U/S moderate-sized vessels detected in soft tissues was detected, by color Doppler high flow was seen inside

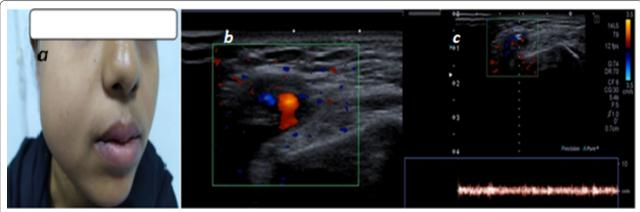

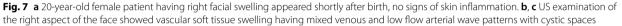

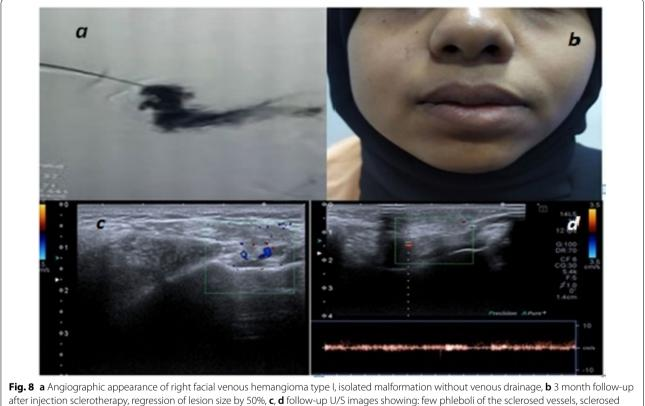

cystic spaces, decreased number of vessels per diameter area (from 5 to 2 vessels/5cm³

these vessels reaching 2.8 m/s with low resistivity indices (Figs. 11, 12).

V. Infantile hemangioma

Correlation between clinical data of infantile hemangioma and US accuracy, US and Doppler examination were able to detect nine cases of infantile hemangioma as well as the two cases of congenital hemangioma.

Infantile hemangiomata were presented in this study. It showed echogenic soft tissue and increased its internal vascularity in the patient's first visit (proliferative phase), follow-up in this case (after 2 years and 8 months)

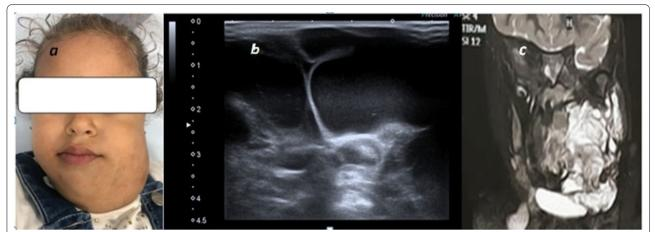

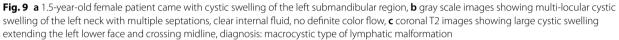

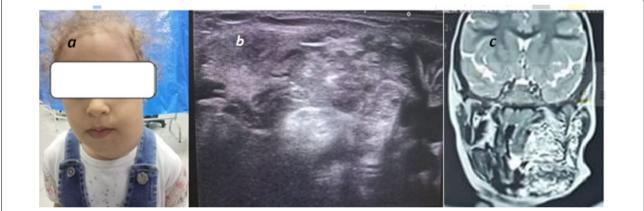

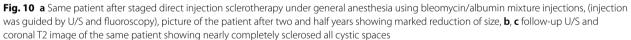

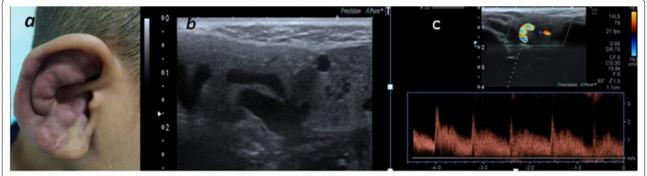

Fig. 11 a 7-year-old male patient: Image of right auricle showing swelling and discoloration of the right auricle, b U/S image showing dilated serpigenous structures, c color Doppler of the lesion showing high flow vascular lesion with aliasing artifacts with PSV reaching 2.8

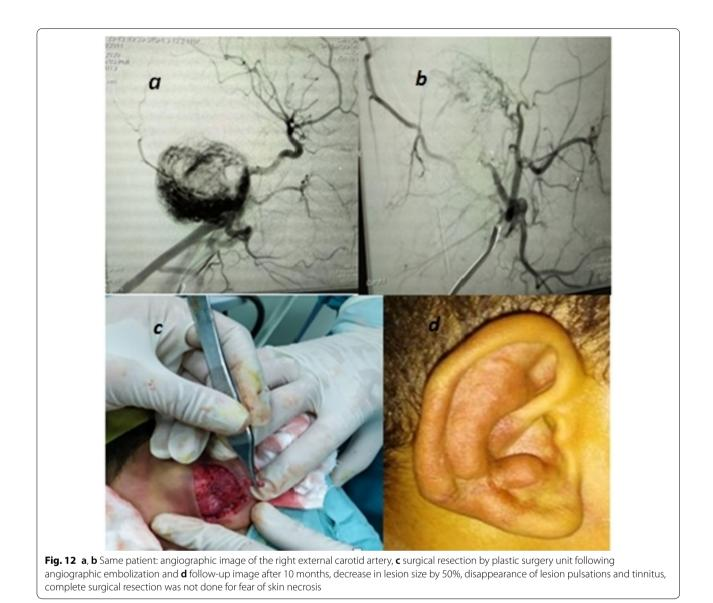

after oral propranolol treatment showed that the lesion p became more echogenic and had subtle residual vascularity, prolonged periods of follow-up were due to COVID 19 lockdown, closing the outpatient clinics and reserving hospitals for only emergency cases (Figs. 13, 14).

In our study, U/S and color Doppler were an efficient tool to exclude swellings that were not vascular in origin; eg: fibrous tumors, dermal lesions, cysts...etc.

Treatment and follow-up

In this study, follow-up of 43 patients was done after treatment; 34 received bleomycin by intra-lesional direct injection (U/S guided), and 2 received endovascular sclerosing agent (Glue) (angiographic guided), 5 received

propranolol, and 2 received corticosteroids injections intra-lesional.

Interval follow-up

In our study, follow-up of our patients was done by U/S every 1-month post-medications and 1 month post-intralesional injections, unless post-injection complaint was reported; as sudden onset of pain, acute redness, hotness progressive enlargement.

Hassan et al. [16] had done follow-up U/S and color Doppler examinations every 3 to 4 weeks; However, Mathur et al. [17] followed their patient's every 2 weeks. From our experience, these variations can vary widely according to patient's education, distance of

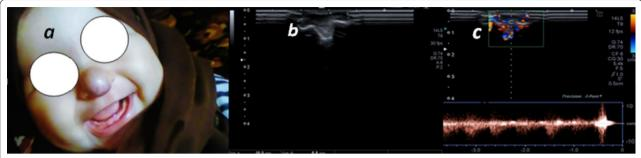

Fig. 13 a Picture of the patient at age of 4 months showing reddish nasal swelling. b, c a 1.8 × 0.8 cm nasal swelling was seen showing internal venous and low flow arterial vascularity

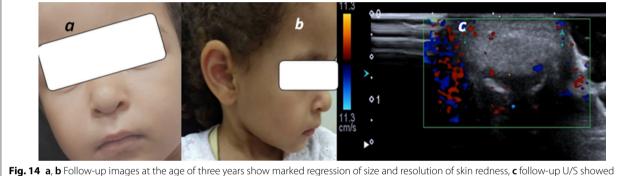

Fig. 14 a, b Follow-up images at the age of three years show marked regression of size and resolution of skin redness, c follow-up U/S show decreased size (1 × 0.5 cm) of lesion as well as its vascularity

travelling and interventional radiologist preferences and experiences.

Complications

U/S and color Doppler examination were efficient in detecting early post-intervention complications. It detected acute superficial thrombo-phlebitis post-sclero-therapy of left pre-auricular venous malformation which was treated conservatively. Skin ulceration/discoloration in case 1 was observed after post-embolization surgical resection; it was treated by regular disinfection and sterile dressing. We observed one case of subacute intralesional hemorrhage in case 5 which was aspirated under general anesthesia.

Follow-up by MR was done 1 months in some cases and at the end of treatment sessions in other cases (to limit exposure to general anesthesia, prolonged examinations and to decrease cost and repeated hospital visits for our patients).

Clinical versus radiological outcome

In our studies, the clinical outcome (pre-and post-procedure photographs and the follow-up notes) in some cases exceeded the radiological outcome (U/S and MR findings), patients had satisfactory results (regarding the cosmetic disfigurement and/or pain) although sizable residual lesions were observed in follow-up U/S and MR images, we believe that this is related to the size of the lesion sclerosed from its superficial prominent component; as the deeper component may be non-visualized and asymptomatic.

Conclusion

This study showed that U/S and color Doppler examination were effective and accurate methods in diagnosis, classification of superficial soft tissue vascular anomalies, detection of early complications after treatment, followup after different treatments applied, it was also beneficial in the exclusion of non-vascular lesions.

Clinical outcomes may proceed radiological outcomes in many cases after treatment of vascular anomalies.

This report may be criticized as the sample size was not large enough for powerful conclusions; other limitations were few patients who were lost to follow-up due to COVID 19 lock down.

Larger scale studies are recommended.

Abbreviations

CT: Computed tomography; EO: Ethanolamine oleate; IH: Infantile haemangiomas; ISSVA: International Society for the Study of Vascular Anomalies; MHz: Mega hertz; MRA: Magnetic resonance angiography; MRI: Magnetic resonance imaging; NO, N: Number; PSV: Peak systolic velocity; SI: Signal intensity; STS: Sodium tetradecylsalfate; US: Ultrasound; VM: Venous malformation; WI: Weighted image.

Acknowledgments

My acknowledgment is for *Prof. Dr. AmrNassef* and *Prof. Dr. Omar Abel-Aziz* Professors of interventional radiology, Faculty of Medicine, Cairo University for their continuous support and providing me with the patients.

Author contributions

AH interviewed the patients, examined them, did the U/S and Doppler scan pre-and post-treatment and wrote the manuscript. KH helped in U/S and Doppler scan, analyzed and interpreted the final patient's data. SN did the interventional procedures either direct or endovascular embolization of the vascular malformations and helped in the patient's follow-up. AS helped in the statistical analysis of data and was a great contributor in the writing process. All authors read and approved the final manuscript.

Funding

Not applicable.

Availability of data and materials

The datasets used and analyzed during the current study are available from the corresponding author on reasonable request.

Declarations

Ethics approval and consent to participate

This study was approved through expedited review by the scientific/ethical committee of the Diagnostic and Interventional Radiology Department as well as the ethical committee of Faculty of Medicine, Cairo University under the code D-26-2019.

Consent for publication

All patients included in this research gave written informed consent to publish the data contained within this study.

Competing interests

The authors declare that they have no financial or non-financial competing interests.

Author details

¹Department of Diagnostic and Interventional Radiology, Faculty of Medicine, Cairo University, 1 Kasr El-ainy Street From El-kalig, Cairo, Egypt. ²Ultrasonography and Doppler Unit, Department of Diagnostic and Interventional Radiology, Faculty of Medicine, Cairo University, 1 Kasr El-Ainy Street From El-kalig, Cairo, Egypt. ³Department of Vascular Surgery, Faculty of Medicine, Cairo University, 1 Kasr El-Ainy Street From El-kalig, Cairo, Egypt.

Received: 25 August 2021 Accepted: 28 March 2022 Published online: 13 April 2022

References

- Samadi K, Salazar GM (2019) Role of imaging in the diagnosis of vascular malformations vascular malformations. Cardiovasc Diagn Ther 9(Suppl 1):S143
- Kollipara R, Odhav A, Rentas KE, Rivard DC, Lowe LH, Dinneen L (2013) Vascular anomalies in pediatric patients: updated classification, imaging, and therapy. Radiol Clin North Am 51(4):659–672
- Navarro OM, Laffan EE, Ngan BY (2009) Pediatric soft-tissue tumors and pseudotumors: MR imaging features with pathologic correlation. Part 1. Imaging approach, pseudotumors, vascular lesions, and adipocytic tumors. Radiographics 29(3):887–906
- ISSVA classification of vascular anomalies. http://issva.org/classification. Published April 2014. Accessed July 2014–June 2015

- Paltiel HJ, Burrows PE, Kozakewich HPW, Zurakowski D, Mulliken JB (2000) Soft-tissue vascular anomalies: utility of US for diagnosis. Radiology 214(3):747–754
- 6. Zheng JW et al (2013) A practical guide to treatment of infantile hemangiomas of the head and neck. Int J Clin Exp Med 6(10):851–860
- Flors L, Leiva-Salinas C, Maged IM, Norton PT, Matsumoto AH, Angle JF, Hugo Bonatti MD et al (2011) MR imaging of soft-tissue vascular malformations: diagnosis, classification, and therapy follow-up. Radiographics 31(5):1321–1340
- Puig S, Aref H, Chigot V, Bonin B, Brunelle F (2003) Classification of venous malformations in children and implications for sclerotherapy. Pediatr Radiol 33:99–103
- Johnson CM, Navarro OM (2017) Clinical and sonographic features of pediatric soft-tissue vascular anomalies part 1: classification, sonographic approach and vascular tumors. Pediatr Radiol 47:1–127-017-3859–0
- 10. Helal AA, Daboos MA (2019) Five years' experience of combined intralesional therapy in infantile hemangioma. Ann Pediatr Surg 15(1):7
- 11. Gruber H, Peer S (2009) Ultrasound diagnosis of soft tissue vascular malformations and tumours. Curr Med Imaging 5(1):55–61
- Chiller KG, Frieden IJ, Arbiser JL (2003) Molecular pathogenesis of vascular anomalies: classification into three categories based upon clinical and biochemical characteristics. Lymphat Res Biol 1(4):267–281
- Esposito F, Ferrara D, Di Serafino M, Diplomatico M, Vezzali N, Giugliano AM, Colafati GS, Zeccolini M, Tomà P (2019) Classification and ultrasound findings of vascular anomalies in pediatric age: the essential. J Ultrasound 22(1):13–25
- Cerbu S, Arghirescu TS, Stănciulescu MC, Timofte CE, Mussuto E, Heredea ER, Horhat ID, Iacob ER, Bîrsăşteanu F, Boia ES (2019) Role of imagistic techniques in diagnosing soft-tissue vascular anomalies in pediatric population–a 5-year experience. Rom J Morphol Embryol 60(2):495–500
- Ballah D, Cahill AM, Fontalvo L, Yan A, Treat J, Low D, Epelman M (2011) Vascular anomalies: what they are, how to diagnose them, and how to treat them. Curr Probl Diagn Radiol 40(6):233–247
- Hassan Y, Osman AK, Altyeb AM (2013) Noninvasive management of hemangioma and vascular malformation using intralesional bleomycin injection. Ann Plast Surg 70(1):70–73
- Mathur NN, Rana I, Bothra R, Dhawan R, Kathuria G, Pradhan T (2005) Bleomycin sclerotherapy in congenital lymphatic and vascular malformations of head and neck. Int J Pediatr Otorhinolaryngol 69(1):75–80

Publisher's Note

Springer Nature remains neutral with regard to jurisdictional claims in published maps and institutional affiliations.

Submit your manuscript to a SpringerOpen[®] journal and benefit from:

- Convenient online submission
- Rigorous peer review
- Open access: articles freely available online
- High visibility within the field
- Retaining the copyright to your article

Submit your next manuscript at > springeropen.com